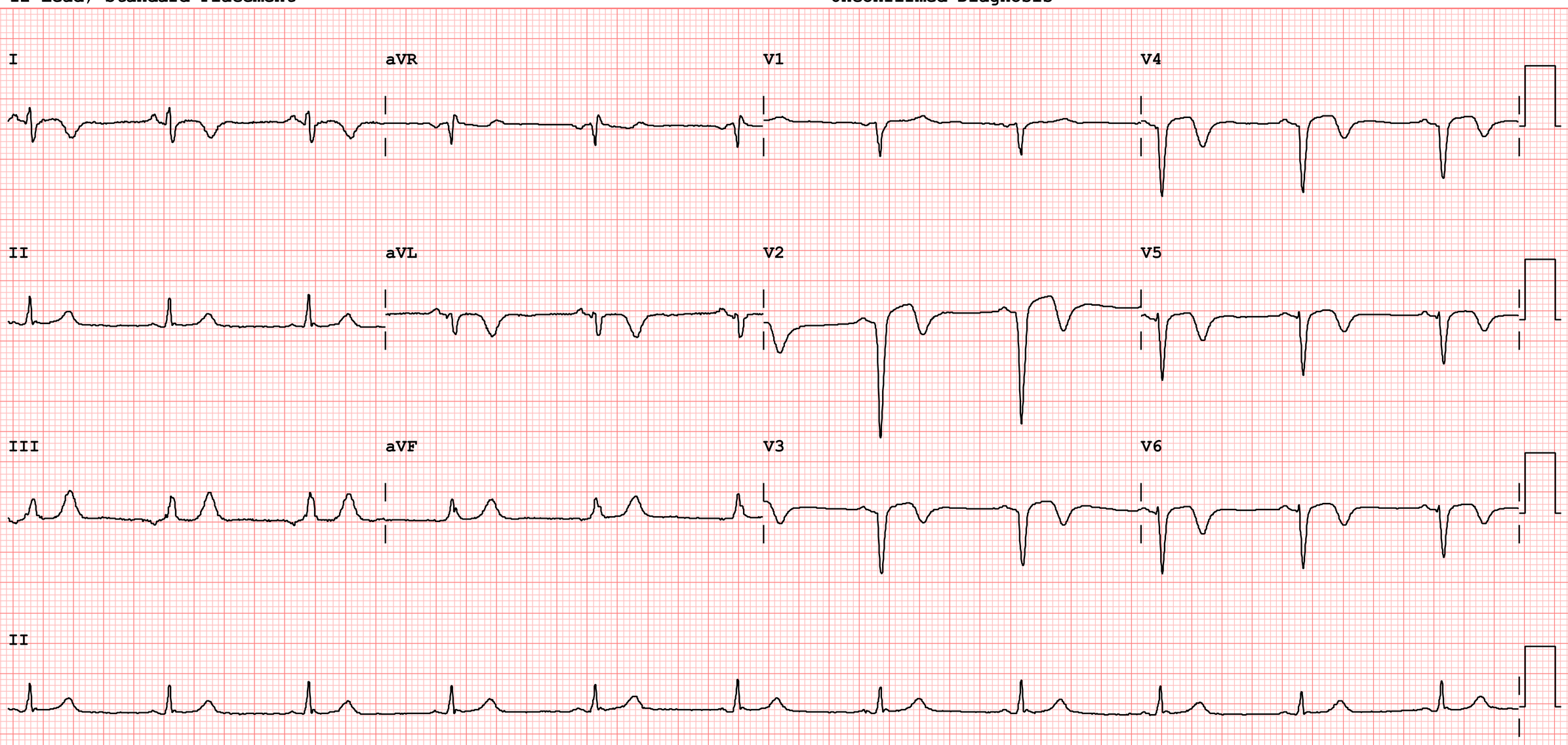
SIDDOJU OMBRAHMAM 14/06/2021 13:21:29

60 Years Male SRINIVASA HEART CENTRE,HNK,WGL.

Rate	64	. SINUS RHYTHM.....normal P axis, V-rate 50- 99
RR	938	. BORDERLINE SHORT PR INTERVAL.....PR int <120mS
PR	117	. PROBABLE ANTEROSEPTAL INFARCT, RECENT.....Q, ST>0.15mV, T neg, V1-V2
QRSD	96	. LATERAL LEADS ARE ALSO INVOLVED.....lat Q or ST-T abnormalities
QT	415	. BASELINE WANDER IN LEAD(S) V2
QTcB	428	
QTcF	424	
--AXIS--		
P	-6	
QRS	100	
T	117	

- ABNORMAL ECG -

12 Lead; Standard Placement Unconfirmed Diagnosis



Device: Speed: 25 mm/sec Limb: 10 mm/mV Chest: 10.0 mm/mV F 60~ 0.15-150 Hz 100B CL P?